

Why I'm here:  
**Debilitated / Severe shell infections /**

Patient : **Duval**  
Species : Green Sea Turtle  
Latin Name: *Chelonia mydas*  
Age : Juvenile  
Gender : Unknown  
Weight : 7.9 lbs / 3.6 kg  
Found : Little Talbot Island,  
Arrived : May 9, 2011  
Rescued by : Florida Fish & Wildlife  
Conservation Commission



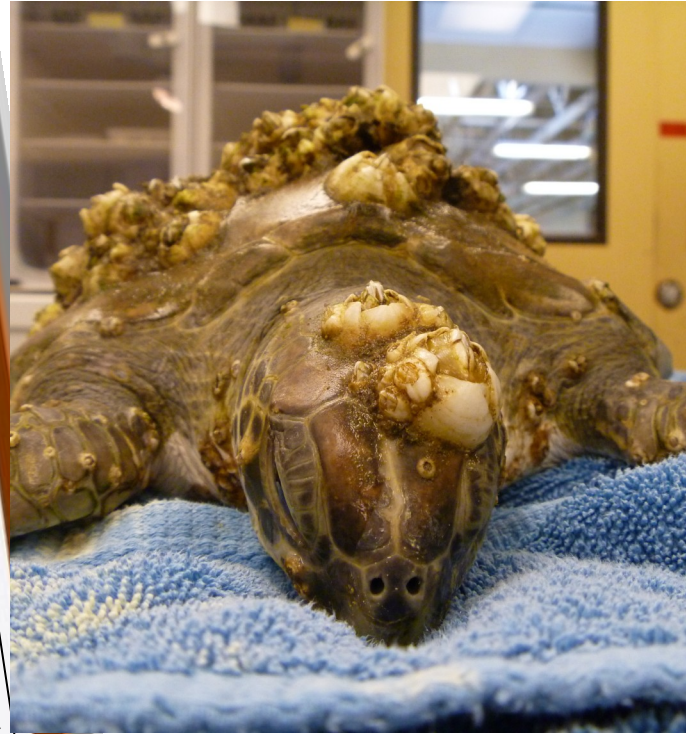

### Exam Findings:

Lethargic

Moderate barnacle load

Severe shell infections / lesions

### Diagnostic Results:

Blood work: Mildly anemic

X-rays: Normal



### TREATMENT FOR: Duval

Iron: Anemia

Amikacin: Antibiotic

Cisapride: Gut motility

Fluid Therapy

Tube feeding

Debridement and bone cement with  
antibiotics on shell lesions

PRESCRIBED: DR. NORTON, DVM  
(MAY BE PREVIOUS OR CURRENT)

Debridement and bone cement with  
antibiotics continues. We are no longer  
tube feeding and blood work is now  
normal.

Current Weight:

**888** LBS

