

Why I'm here:

Swallowed Fish Hook

Patient :
Species :
Latin :
Age :
Gender :
Weight :
Found :
Arrived :

DOLLY
Kemp's Ridley
Lepidochelys kempii
Juvenile
Unknown
12 lbs.
Jekyll Island, GA
January 17, 2007



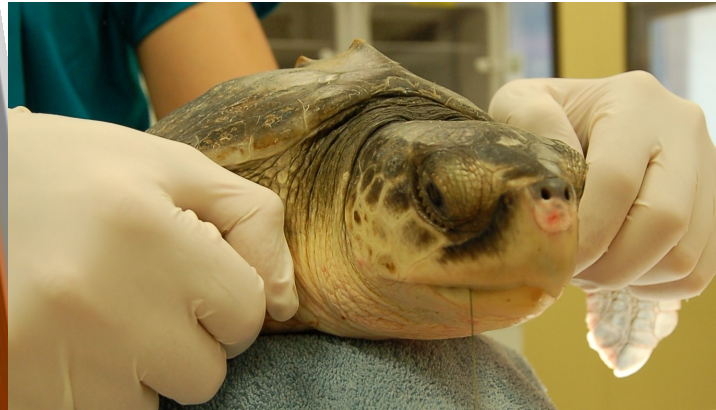

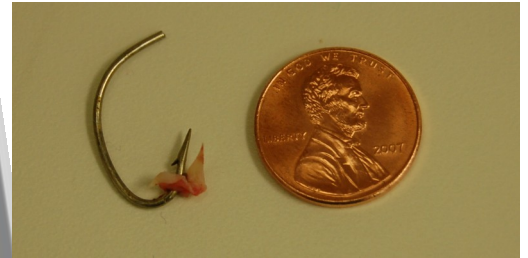

Exam Findings:

LETHARGIC

**HEAVY BARNICLE LOAD ON
PLASRTON AND CARAPACE**

OLD PROPELLAR INJURIES

VERTIBRAL FRACTURE CAUSING



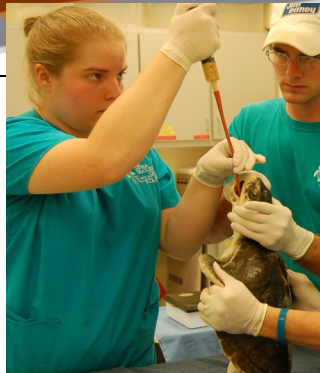

TREATMENT FOR: DOLLY

SURGERY TO REMOVE FISH
HOOK

CEFTAZIDIME : ANTIBIOTIC

METACAM : PAIN RELIEF

TUBE FEEDING

PRESCRIBED: DR. NORTON, DVM
(MAY BE PREVIOUS OR CURRENT)

Current Weight:

**TRANSFERRED
11/23/08**

